Original Article

The long-term vascular and myocardial outcomes in selected Kawasaki disease patients with regression of giant coronary artery aneurysms

Samuel C. Kung[1], Koichi Miyata[1], Gabrielle M. Colvert[2], Andrew M. Kahn[3], Lori B. Daniels[3], Shinsuke Hoshino[1], Kirsten B. Dummer[1,4], Ian Fraser Golding[1,4], Samantha Roberts[1,4], Chisato Shimizu[1], Adriana H. Tremoulet[1,4], Elliot R. McVeigh[2], John B. Gordon[5] and Jane C. Burns[1,4]

[1]Department of Pediatrics, University of California San Diego, La Jolla, CA, USA; [2]Department of Bioengineering, University of California San Diego, La Jolla, CA, USA; [3]Division of Cardiovascular Medicine, University of California San Diego, La Jolla, CA, USA; [4]Rady Children's Hospital San Diego, San Diego, CA, USA and [5]San Diego Cardiac Center, San Diego, CA, USA

Abstract

Background: Giant coronary artery aneurysms and myocardial fibrosis after Kawasaki disease may lead to devastating cardiovascular outcomes. We characterised the vascular and myocardial outcomes in five selected Kawasaki disease patients with a history of giant coronary artery aneurysms that completely regressed. *Methods:* Five patients were selected who had giant coronary artery aneurysm in early childhood that regressed when studied 12–33 years after Kawasaki disease onset. Coronary arteries were imaged by coronary CT angiography, and coronary artery calcium volume scores were determined. We used endocardial strain measurements from CT imaging to assess myocardial regional wall function. Calprotectin and galectin-3 (gal-3) as biomarkers of inflammation and myocardial fibrosis were measured by enzyme-linked immunosorbent assay. *Results:* The five selected patients with regressed giant coronary artery aneurysms had calcium scores of zero, normal levels of calprotectin and gal-3, and normal appearance of the coronary arteries by coronary computed tomography angiography. CT strain demonstrated normal peak systolic and diastolic strain patterns in four of five patients. In one patient with a myocardial infarction at the time of Kawasaki disease diagnosis at the age of 10 months, CT strain showed altered global longitudinal strain, reduced segmental peak strain, and reduced diastolic relaxation patterns in multiple left ventricle segments. *Conclusions:* These patients illustrate that regression of giant aneurysms after Kawasaki disease is possible with no detectable calcium, normal biomarkers of inflammation and fibrosis, and normal myocardial function. Individuals with regressed giant coronary artery aneurysm still require longitudinal surveillance to assess the durability of this favourable outcome.

Introduction

Kawasaki disease is an acute vasculitis of childhood and the leading cause of paediatric acquired heart disease in developed countries.[1,2] Structural damage to the coronary arteries resulting in coronary artery aneurysms in 20–25% of untreated children can lead to thrombosis, stenosis, and myocardial infarction. Giant coronary artery aneurysms have been associated with poor long-term outcomes.[2] In a study of 34 Japanese adults with giant coronary artery aneurysms followed for up to 39 years, 6% died, 23% suffered a myocardial infarction, and 37% underwent coronary artery bypass surgery with an event-free survival rate of only 36%.[3] Most recently, the event-free survival among 273 Japanese patients with giant coronary artery aneurysms at 10 years was 52% for males and 75% for females.[4]

While vascular remodelling with normalisation of the luminal diameter is a well-recognised phenomenon, giant coronary artery aneurysms are less likely to regress. One-year follow-up of giant coronary artery aneurysms in 34 Japanese children showed no regression of coronary artery aneurysms.[5] Medium-term outcomes have been described in a North American cohort of 440 patients with giant coronary artery aneurysms.[6] Of the 93 patients followed for 10 years, 57% had normalisation of luminal diameter. Even though giant coronary artery aneurysm can regress, the extent of residual damage to the arterial wall has not been well characterised.

It is well documented that myocarditis is a universal feature of acute Kawasaki disease with endomyocardial biopsies showing histologic evidence of myocardial inflammation.[7,8] Autopsy studies of young adults who died of myocardial infarction due to thrombosis of large aneurysms

CAMBRIDGE
UNIVERSITY PRESS

have shown bridging fibrosis in the myocardium.[9,10] Cardiac MRI and speckle tracking echocardiogram studies found decreased left ventricular strain in Kawasaki disease patients without myocardial infarction, and reduced myocardial perfusion reserve even in patients with remodelled coronary artery aneurysms.[11–13] The long-term effects of inflammation from Kawasaki disease on myocardial structure and function have yet to be fully characterised. Thus, detailed assessment in patients who have developed giant coronary artery aneurysm is critically important.

We selected five patients for in-depth study who had documented giant coronary artery aneurysms during their acute Kawasaki disease in early childhood with subsequent normalisation of the internal diameter by transthoracic echocardiogram. All patients were initially diagnosed and treated at our centre, which permitted a complete assessment of the coronary artery remodelling over time. We characterised the structure of the arterial wall by coronary computed tomography angiography and calcium volume scoring and assessed myocardial function by endocardial strain analysis. Biomarkers assessed ongoing chronic inflammation and fibrosis long after Kawasaki disease.

Methods

Study population

From a longitudinal cohort of Kawasaki disease patients at Rady Children's Hospital San Diego and the San Diego Cardiac Center, the study included patients who met the following criteria: a) patients had giant coronary artery aneurysm in the acute phase with maximal coronary artery Z scores ≥ 10 (Z score defined as internal diameter of the left anterior descending coronary artery or right coronary artery normalised for body surface area and expressed as standard deviation units)[2], b) had sequential imaging studies over time demonstrating complete normalisation of the coronary artery internal diameter. The study was approved by the University of California San Diego's Institutional Review Board. All subjects or their parents gave signed consent or assent for the study as appropriate.

Sample collection and biomarker measurement

Plasma samples were collected at the time of the coronary computed tomography angiography and stored at -80°C. We measured plasma levels of calprotectin and galectin-3 (gal-3) by enzyme-linked immunosorbent assay according to the manufacturer's instructions (R & D Systems, Minneapolis, MN, USA). For comparison, we measured biomarker levels in 88 healthy young adults (median age 22.2 years, interquartile range 20.8–24.3, 48% male) as previously described.[14]

Coronary computed tomography angiography and coronary artery calcium score

Gated coronary computed tomography angiography was performed using a 256-slice GE Healthcare (Chicago, IL) Revolution CT scanner and iodinated contrast (Omnipaque 350). After localisation, a prospectively gated, non-contrast coronary artery calcium scan was obtained. Approximately 75 ml of contrast was administered intravenously at 5 mL/sec followed by a 90 ml saline flush, and 0.625 mm images were obtained through the heart using padded prospective gating during diastole, combined with additional imaging using lower tube current throughout the cardiac cycle. Total radiation doses were 1.5–4.4 mSv (median 2.7 mSv)

(using a conversion factor of 0.014 mSv/mGy·cm), including the 0.5–1.0 mSv of additional radiation given to permit time-resolved imaging throughout the cardiac cycle for CT strain analysis.

Cardiac CT functional analysis

To measure regional endocardial strain from the 4-dimensional CT images, the left ventricular blood pool was first segmented in 3D in ITK-snap (ver. 3.6.2).[15] Then, point-cloud registration and calculation of the fractional area change on the endocardial surface occurred in MATLAB (2018b, Mathworks, Natick, MA) as previously published.[16–18] Regional endocardial shortening from CT (RS_{CT}) was defined as fractional area change -1. High-resolution dynamic maps of RS_{CT} visualised the endocardial surface, and bullseye plots were generated to illustrate cardiac function during one heartbeat. RS_{CT} vs. time plots were constructed for 16 American Heart Association segments (excluding the apical cap, #17), and peak strain and diastolic relaxation rate were computed.[19] Peak strain was the minimum point on the RS_{CT} vs. time curve. Diastolic relaxation rate was defined as the slope of the curve within a 100-millisecond window after peak strain occurred. Averaging peak strain and diastolic relaxation rate over all segments yielded global peak strain and global diastolic relaxation rate, respectively. Global longitudinal strain was also computed from the CT images. Endocardial contours from the valve plane through the apex and back up to the valve plane were drawn through the left ventricular myocardium in Osirix in 2- and 4-chamber views at end-diastole and end-systole. Global longitudinal strain was defined as $GLS = (L_{ES} - L_{ED})/L_{ED}$

where L_{ES} and L_{ED} are the length of the contour at end-systole and end-diastole, respectively. An average global longitudinal strain was computed from the two orthogonal views. CT functional analyses were compared to values generated from 15 healthy adults (8 males, 7 females), mean age 58 ± 11 years, and left ventricular ejection fraction from 4D CT of 69% ± 5%.

Exercise stress echocardiography

Patients had exercise stress test by standard Bruce protocol treadmill or bicycle ergometer. Transthoracic echocardiography was performed at rest before exercise and immediately after exercise.

Statistics

Mean and standard deviation were calculated for global and segmental peak strain and diastolic relaxation rate and global longitudinal strain. Biomarker concentrations for patients and healthy controls were expressed as median and interquartile range and compared by Wilcoxon rank sum test. Peak strain, global longitudinal strain, and biomarker values > 2 SD above the mean and diastolic relaxation rates > 2 SD below the mean for healthy control groups were considered abnormal.

Results

From a longitudinal cohort of 1,780 Kawasaki disease patients, there were 45 (2.5%) giant coronary artery aneurysm patients with maximal right coronary artery and/or left anterior descending coronary artery coronary artery Z scores ≥ 10. From these 45 patients, we selected five Kawasaki disease patients who met the inclusion criteria with normalisation of the internal diameter by transthoracic echocardiogram (Table 1).

Table 1. Demographic and clinical characteristics of the study population

Patient	Age/Sex	Race/Ethnicity	Age of KD Onset; Initial treatment	Interval between KD Onset and CT	Z_{max}; Illness Day	CV Risk Factors	LVEF	Stress echocardiography	CV Events	CT Calcium Score (mm^3)
1	13y/M	Vietnamese	12 months IVIG x 2 infliximab, aspirin, clopidogrel	12y	LAD 11.5 RCA 7.4 Day 27	None	69.8%	Normal	None	0
2	13y/M	Hispanic	3 months IVIG, infliximab, aspirin	13y	RCA 13.5, LAD 12.0 Day 24	None	67.1%	Normal	None	0
3	15y/M	Filipino	3 months IVIG, aspirin, clopidogrel	15y	RCA 10.1 LAD 4.8 Day 46	None	64.4%	Normal	None	0
4	24y/M	Hispanic	10 months IVIG x 2, aspirin, Warfarin	23y	LAD 10.0 RCA 8.1 Day 24	Previous smoker	51.0%	Apical akinesis	10m: Anterolateral MI EF 37% 22y: CVA 23y: CVA	0
5	35y/F	Caucasian	18months* aspirin, persantine	33y	LAD 10.8 RCA 6.5 Day 14	None	73.6%	ND	None	0

Z_{max} is defined as the maximum Z score (internal dimension of coronary artery normalised for body surface area) by echocardiogram within one year after KD onset. Illness day: first day of fever is defined as illness day 1. *This patient was diagnosed prior to the approval of IVIG as standard treatment for KD. Abbreviations: y = years; mos = months; KD = Kawasaki disease; IVIG = intravenous immunoglobulin; LAD= left anterior descending artery; RCA = right coronary artery; MI = myocardial infarction; CVA = cerebrovascular accident; CV = cardiovascular; LVEF = left ventricular ejection fraction; CT = computed tomography; ND = no data.

Table 2. CT regional shortening (RS$_{CT}$) parameters in KD patients compared to healthy controls

Patient	Global Peak Strain (RS$_{CT}$)	Global Diastolic Relaxation Rate (RS$_{CT}$/s)	Global Longitudinal Strain (GLS, %)
Healthy Controls ($n = 15$)	-0.31 ± 0.05	1.20 ± 0.3	-21.1 ± 2.6
KD patients			
1	-0.31	1.82	-28.4
2	-0.28	1.23	-21.2
3	-0.28	1.00	-21.2
4	-0.23	0.86	-16.7
5	-0.30	1.35	-22.1

Values for healthy controls expressed as mean (± SD). Abbreviation: CAAs, coronary artery aneurysms.
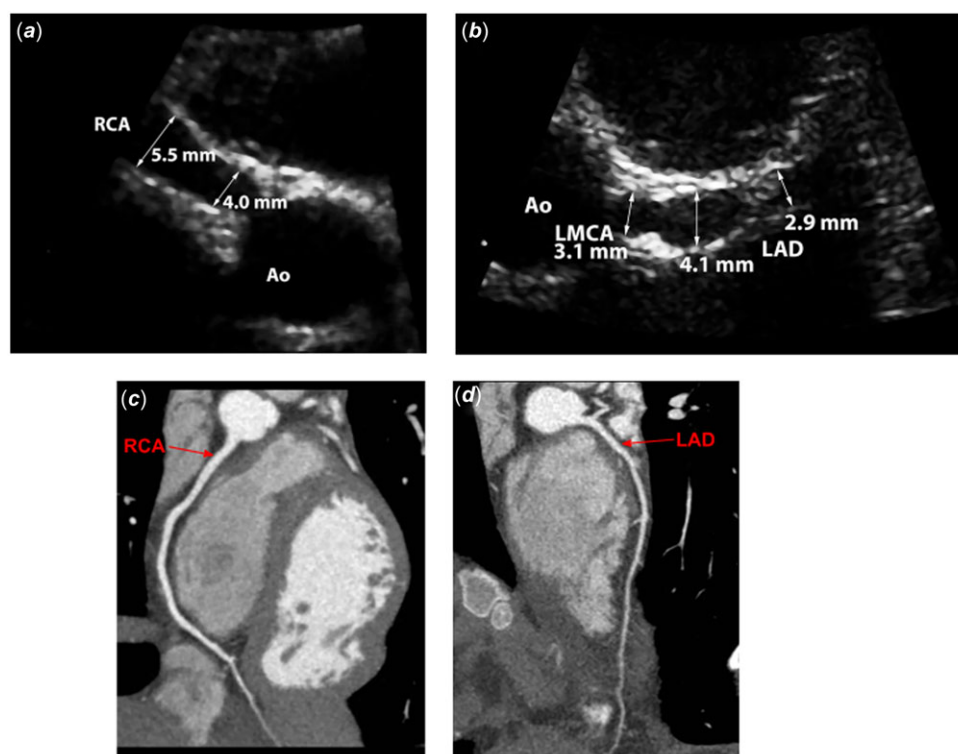

Figure 1. Imaging of the coronary artery aneurysms by echocardiography during acute KD with paired CCTA images performed 13 years later. Echocardiography was performed during the acute phase of KD in patient #2 (age 3 months). These images were obtained in a parasternal short-axis view. Patient #2 had (*a*) dilatation of the proximal right coronary artery (5.5 mm, Z-score + 13.5), (*b*) dilatation of the left main coronary artery (3.1 mm, Z-score + 3.5), and an aneurysm of the left anterior descending coronary artery (4.1 mm, Z-score + 12) that then tapered to a diffusely dilated LAD (2.9 mm, Z-score + 6.6). (*c* and *d*) CCTA images show complete regression of his right CAA (C) and LAD CAA (D) 13 years later.

Among the 40 giant coronary artery aneurysm patients with only partial or no remodelling, 16/40 (40%) patients had their onset at ≤ 1 yr. as compared to 4/5 (80%) of the completely remodelled patients.

Four patients (#1–3, #5) with normalised giant coronary artery aneurysms by transthoracic echocardiogram and no prior history of myocardial infarction at the time of CT imaging had normal coronary arteries, zero coronary artery calcium, normal left ventricular ejection fraction, and RS$_{CT}$ with normal global peak strain and diastolic relaxation patterns (Table 2, Figure 1). Plasma levels of calprotectin and gal-3 did not differ from healthy young adult controls (Table 3). Stress echocardiography with a standard Bruce protocol was also normal in patients #1–3, but data were not available for patient #5 (Table 1).

One patient (#4) was a 24-year-old Hispanic male who was diagnosed on day 24 of fever at age 10 months. He presented with an anterolateral myocardial infarction and had one giant coronary artery aneurysm (left anterior descending coronary artery Z$_{max}$ 10.0) and one large coronary artery aneurysm (right coronary artery Z$_{max}$ 8.1) with a left ventricular ejection fraction of 37% at the time of Kawasaki disease diagnosis. Transthoracic echocardiogram demonstrated septal and posterolateral left ventricular wall dyskinesis. He was treated with intravenous immunoglobulin, aspirin, and warfarin, which the family subsequently discontinued. Although his aneurysms remodelled, he later developed an apical thrombus that resulted in two cardioembolic strokes during early adulthood. Coronary computed tomography angiography 23 years after Kawasaki disease

Table 3. Biomarker concentrations in KD patients and controls

Patient	Calprotectin (ng/ml)	Galectin-3 (ng/ml)
Healthy controls ($n = 88$)	536.5 (± 756.8)	5.7 (± 2.1)
1	452.4	7.7
2	254.5	5.4
3	171.2	4.6
4	853.0	6.0
5	505.3	6.1

Values for healthy controls expressed as mean (± SD).

onset demonstrated normal coronary arteries, a left ventricular ejection fraction of 51%, and a coronary artery calcium score of zero. RS_{CT} detected left ventricular apical thinning and hypokinetic apical segments, consistent with his prior anterolateral MI (Figure 2, **Supplemental Table 1**). Regional diastolic relaxation rate was reduced in the apical anterior and apical septal segments (AHA segments 13 and 14, respectively) (Figure 3, **Supplemental Table 2**). Stress echocardiography demonstrated apical akinesis. Plasma concentrations of calprotectin and gal-3 were similar to those of healthy young adult controls.

Discussion

We report a rare outcome in five selected individuals with a history of giant coronary artery aneurysm due to Kawasaki disease and subsequent normalisation by echocardiography. We examined coronary artery structure, myocardial strain, diastolic function, and biomarkers of inflammation and myocardial fibrosis. All five patients had complete regression of giant coronary artery aneurysms and no detectable coronary artery calcium. Four patients with no previous history of myocardial infarction had normal global systolic and diastolic myocardial function. One patient with a myocardial infarction at the time of diagnosis in infancy had impaired regional systolic and diastolic strain abnormalities. No patient had elevated levels of biomarkers for inflammation and fibrosis.

Since giant coronary artery aneurysms can lead to devastating cardiovascular outcomes and only half will regress to a normal luminal diameter, a remarkable finding of our study was complete remodelling of the giant coronary artery aneurysms with no coronary calcification, normal biomarkers, and normal left ventricular strain. In a 10 to 21-year follow-up study of patients with Kawasaki disease and coronary artery aneurysms from the pre-IVIG era in Japan, none of the giant aneurysms showed regression ($n = 26$).[20] One-year follow-up of giant coronary artery aneurysms in 34 Japanese children during the intravenous immunoglobulin era also showed no regression.[5] The most recent report from Japan described that only 36% of 221 patients with giant right coronary artery aneurysms and 29% of 98 patients with left anterior descending coronary artery giant aneurysms had regression at 10 years.[21] In a Boston and San Diego cohort of 36 patients with giant coronary artery aneurysms, only 19% had regression at two years.[22] A more favourable experience was reported for a combined North American and Taiwanese cohort of 440 patients with giant coronary artery aneurysms showed that 57% had normalisation of luminal diameter at 10 years.[6] All study patients had the onset of their initial illness at the age of 18 months
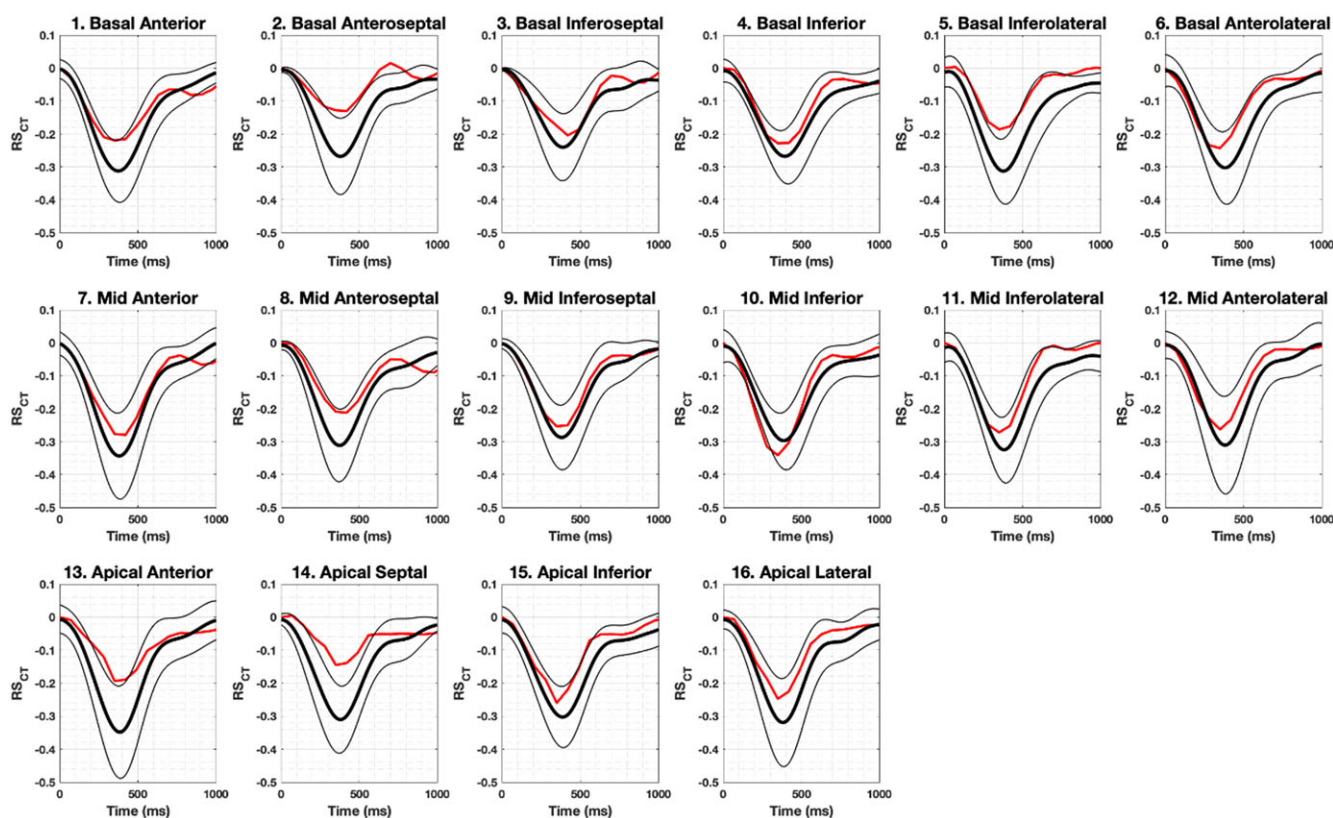

Figure 2. AHA CT strain plots for KD patient with prior MI. Myocardial regional strain (RS_{CT}) versus time for one cardiac cycle across 16 LV segments for patient #4 (in red). Mean RS_{CT} values for healthy adults (bold, black) ± two standard deviations (thin, black).
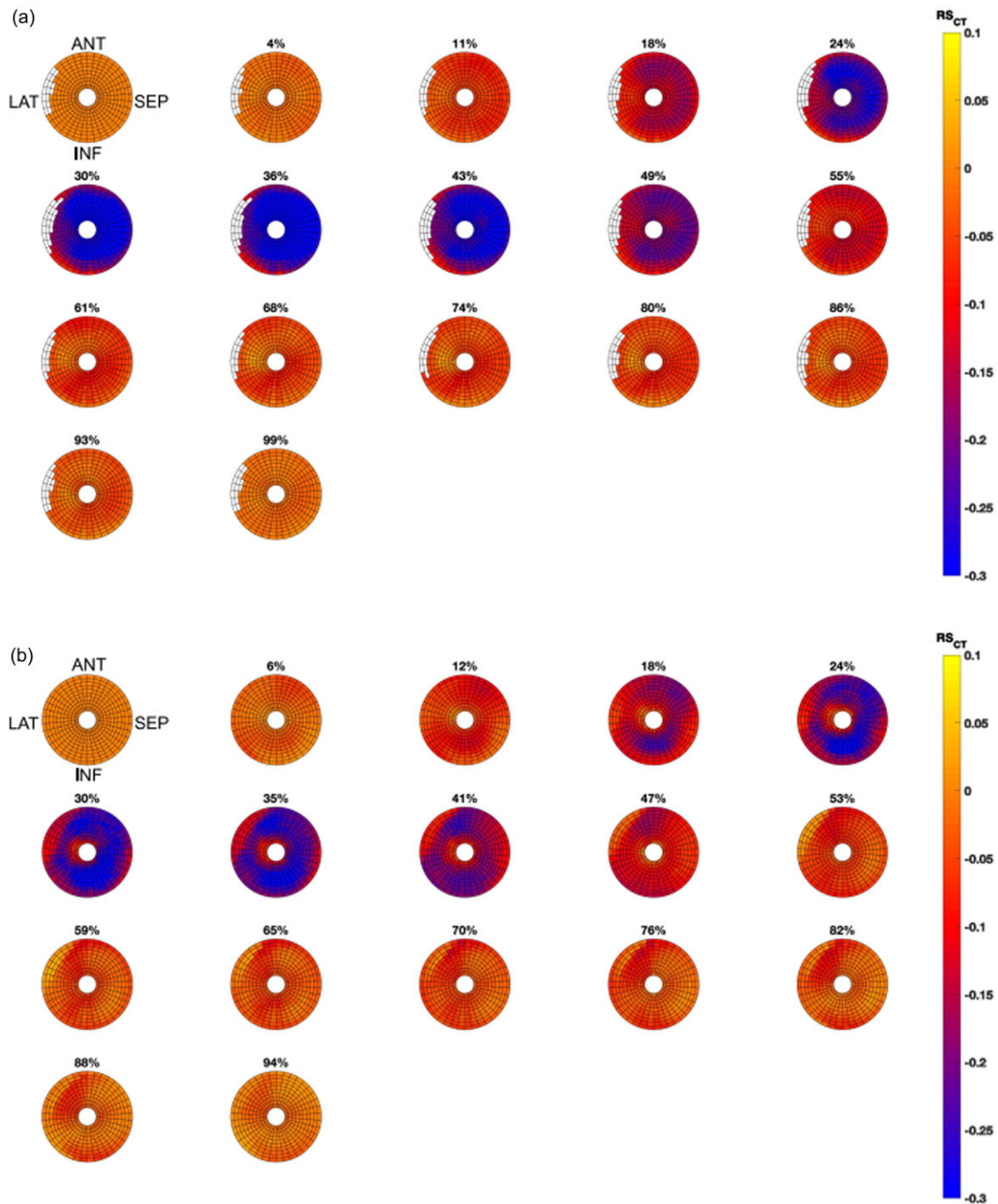
Figure 3. Bullseye diagram for KD patient with prior MI. (**a**) Bullseye diagram for a normal subject. Each plot represents a single point in time of one cardiac cycle (% cardiac cycle noted above each plot). First plot (upper left corner) is end diastole, where RS_{CT} is 0 (orange) in all AHA segments. Blue represents areas of regional shortening. Uniform color changes in all regions throughout cardiac cycle reflect normal contraction and relaxation. White areas represent the LV outflow tract. (**b**) Bullseye diagram for patient #4. Abnormal strain in several apical segments during end systole consistent with prior anterolateral MI.

or younger. This young age of onset may account for the more favourable outcome compared to previous reports.[6,21]

In late convalescent paediatric and adult Kawasaki disease patients with persistent giant coronary artery aneurysms or a history of low ejection fraction during the acute illness (Kawasaki disease shock syndrome), elevated plasma levels of calprotectin and gal-3, and elevated serum levels of C-terminal propeptide of procollagen type I, proteins involved in inflammation and myocardial fibrosis, suggest underlying chronic inflammation and fibrosis long after acute Kawasaki disease resolution.[14,23,24] In addition, endomyocardial biopsies and autopsies performed on Kawasaki disease patients months to decades after the acute illness have demonstrated varying degrees of myocardial fibrosis, hypertrophy, degeneration, and disarray, particularly among those with coronary artery aneurysms.[7,8,25]

While the histologic studies have been consistent, imaging studies have produced conflicting results. Some CMRI studies have detected fibrosis and wall motion abnormalities only in Kawasaki

disease patients with coronary artery aneurysm and prior MIs.[26,27] However, other cardiac magnetic resonance imaging and speckle tracking echocardiogram studies found decreased strain in several left ventricular segments in Kawasaki disease patients even without myocardial infarction, and diastolic dysfunction in Kawasaki disease patients with a history of coronary artery dilation.[11,12,28] Cardiac magnetic resonance imaging studies conducted five years post-Kawasaki disease onset documented reduced mean and segmental myocardial perfusion reserve indices even in Kawasaki disease patients with remodelled coronary artery aneurysms.[13] Average left ventricular circumferential and longitudinal strain tended to be lower compared to healthy controls.[29] In this study, CT strain analysis revealed normal global systolic and diastolic myocardial function in patients with no previous history of myocardial infarction up to three decades after Kawasaki disease onset. CT strain is an image analysis technique that can be easily added to coronary computed tomography angiography, which is routinely performed in these patients to monitor coronary artery aneurysms. Low-dose radiation images are obtained throughout the cardiac cycle, which requires only a small amount of radiation (0.5–1.0 mSv, or roughly equivalent to 5–10 chest X-rays).

While coronary computed tomography angiography can evaluate arterial wall characteristics in regions where there was previously an aneurysm, invasive angiography only defines the lumen diameter unless intravascular ultrasound is also performed. A normal lumen diameter may be associated with myointimal proliferation and calcification in the arterial wall that essentially fills in the aneurysm. Such an artery, however, is clearly abnormal and may undergo further remodelling leading to stenosis. Endothelial cell dysfunction leading to vasodilatory and vasoconstrictive abnormalities at the site of regressed coronary artery aneurysms has been reported.[30] Acute coronary syndrome has also been documented in patients with remodelled coronary artery aneurysms.[31,32] Thus, long-term follow up for this patient population is warranted.

We recognise limitations to our study including the small number of selected patients, which precludes an assessment of factors that contributed to their favourable outcome. In addition, the healthy adult CT strain values and biomarker control values were derived from healthy control subjects who were slightly older than the Kawasaki disease patients. Additional imaging including cardiac magnetic resonance imaging with T1-weighted mapping and late gadolinium enhancement may have uncovered additional myocardial changes in this patient population. In the absence of endomyocardial biopsies, we could not assess the possibility of subclinical myocardial fibrosis. Without histology, the architecture of the arteries with normal appearance by CT imaging could not be evaluated. The absence of coronary artery calcium could be due to the short interval between Kawasaki disease onset and evaluation as coronary artery calcium is known to increase over time. However, in our previous reports of coronary artery calcium complicating coronary artery aneurysm after Kawasaki disease, all patients with giant aneurysms had detectable coronary artery calcium after 10 years.[33,34]

In conclusion, a detailed study of five selected patients with giant coronary artery aneurysms following Kawasaki disease in early childhood demonstrated normal coronary artery anatomy with no detectable calcium and normal levels of biomarkers for inflammation and fibrosis. In the four patients with no previous history of myocardial infarction, CT strain, a cine CT-based imaging technique, demonstrated normal function with no diastolic or systolic regional wall motion abnormalities. The genetic or environmental determinants of coronary artery aneurysm resolution in these five individuals remain unknown and are fertile ground for future enquiry. While the results of this study are encouraging for this small subset of patients, further longitudinal evaluation will be needed to determine the durability of these favourable outcomes.

References

1. Newburger JW, Takahashi M, Burns JC. Kawasaki disease. J Am Coll Cardiol 2016; 67: 1738–1749.
2. McCrindle BW, Rowley AH, Newburger JW, et al. American Heart Association Rheumatic Fever E, Kawasaki Disease Committee of the Council on Cardiovascular Disease in the Y, Council on C, Stroke N, Council on Cardiovascular S, Anesthesia, Council on E, Prevention. Diagnosis, treatment, and long-term management of kawasaki disease: a scientific statement for health professionals from the American heart association. Circulation 2017; 135: e927–e99.
3. Tsuda E, Hamaoka K, Suzuki H, et al. A survey of the 3-decade outcome for patients with giant aneurysms caused by Kawasaki disease. Am Heart J 2014; 167: 249–258.
4. Miura M, Kobayashi T, Kaneko T, et al. Association of severity of coronary artery aneurysms in patients with Kawasaki disease and risk of later coronary events.. JAMA Pediatr 2018; 172: e180030.
5. Tsuda E, Hashimoto S. Time course of coronary artery aneurysms in Kawasaki disease. J Pediatr 2021; 230: 133–139.e2.
6. McCrindle BW, Manlhiot C, Newburger JW, et al. International Kawasaki Disease Registry. Medium-term complications associated with coronary artery aneurysms after Kawasaki disease: a study from the international kawasaki disease registry. J Am Heart Assoc 2020; 9: e016440.
7. Yonesaka S, Takahashi T, Matubara T, et al. Histopathological study on Kawasaki disease with special reference to the relation between the myocardial sequelae and regional wall motion abnormalities of the left ventricle. Jpn Circ J 1992; 56: 352–358.
8. Yonesaka S, Takahashi T, Eto S, et al. Biopsy-proven myocardial sequels in Kawasaki disease with giant coronary aneurysms. Cardiol Young 2010; 20: 602–609.
9. Shimizu C, Sood A, Lau HD, et al. Cardiovascular pathology in 2 young adults with sudden, unexpected death due to coronary aneurysms from Kawasaki disease in childhood. Cardiovasc Pathol 2015; 24: 310–316.

10. Orenstein JM, Shulman ST, Fox LM, et al. Three linked vasculopathic processes characterize Kawasaki disease: a light and transmission electron microscopic study. PLoS ONE 2012; 7: e38998.

11. Dedeoglu R, Barut K, Oztunc F, et al. Evaluation of myocardial deformation in patients with Kawasaki disease using speckle-tracking echocardiography during mid-term follow-up. Cardiol Young 2017; 27: 1377–1385.

12. Yu W, Wong SJ, Cheung YF. Left ventricular mechanics in adolescents and young adults with a history of Kawasaki disease: analysis by three-dimensional speckle tracking echocardiography. Echocardiography 2014; 31: 483–491.

13. Bratis K, Chiribiri A, Hussain T, et al. Abnormal myocardial perfusion in Kawasaki disease convalescence. JACC Cardiovasc Imaging 2015; 8: 106–108.

14. Hoshino S, Jain S, Shimizu C, et al. Biomarkers of inflammation and fibrosis in young adults with history of Kawasaki disease. Int J Cardiol Heart Vasc 2021; 36: 100863.

15. Yushkevich PA, Piven J, Hazlett HC, et al. User-guided 3D active contour segmentation of anatomical structures: significantly improved efficiency and reliability. Neuroimage 2006; 31: 1116–1128.

16. Pourmorteza A, Schuleri KH, Herzka DA, Lardo AC, McVeigh ER. A new method for cardiac computed tomography regional function assessment: stretch quantifier for endocardial engraved zones (SQUEEZ). Circ Cardiovasc Imaging 2012; 5: 243–250.

17. McVeigh ER, Pourmorteza A, Guttman M, et al. Regional myocardial strain measurements from 4DCT in patients with normal LV function. J Cardiovasc Comput Tomogr 2018; 12: 372–378.

18. Colvert GM, Manohar A, Contijoch FJ, et al. Novel 4DCT method to measure regional left ventricular endocardial shortening before and after transcatheter mitral valve implantation. Struct Heart 2021; 5: 410–419.

19. CerqueiraMD, WeissmanNJ, DilsizianV, et al. American Heart Association Writing Group on Myocardial S, Registration for Cardiac Imaging. Standardized myocardial segmentation and nomenclature for tomographic imaging of the heart. A statement for healthcare professionals from the Cardiac Imaging Committee of the Council on Clinical Cardiology of the American Heart Association. Circulation 2002; 105: 539–542.

20. Kato H, Sugimura T, Akagi T, et al. Long-term consequences of Kawasaki disease. A 10- to 21-year follow-up study of 594 patients. Circulation 1996; 94: 1379–1385.

21. Kato T, Miura M, Kobayashi T, et al. Analysis of coronary arterial aneurysm regression in patients with Kawasaki disease by aneurysm severity: factors associated with regression. J Am Heart Assoc 2023; 12: e022417.

22. Friedman KG, Gauvreau K, Hamaoka-Okamoto A, et al. Coronary artery aneurysms in Kawasaki disease: risk factors for progressive disease and adverse cardiac events in the US population. J Am Heart Assoc 2016; 5: e003289.

23. Lech M, Guess J, Duffner J, et al. Circulating markers of inflammation persist in children and adults with giant aneurysms after Kawasaki disease. Circ Genom Precis Med 2019; 12: e002433.

24. Numano F, Shimizu C, Jimenez-Fernandez S, et al. Galectin-3 is a marker of myocardial and vascular fibrosis in Kawasaki disease patients with giant aneurysms. Int J Cardiol 2015; 201: 429–437.

25. Liu AM, Ghazizadeh M, Onouchi Z, Asano G. Ultrastructural characteristics of myocardial and coronary microvascular lesions in Kawasaki disease. Microvasc Res 1999; 58: 10–27.

26. Tacke CE, Romeih S, Kuipers IM, Spijkerboer AM, Groenink M, Kuijpers TW. Evaluation of cardiac function by magnetic resonance imaging during the follow-up of patients with Kawasaki disease. Circ Cardiovasc Imaging 2013; 6: 67–73.

27. Mavrogeni S, Papadopoulos G, Douskou M, et al. Magnetic resonance angiography, function and viability evaluation in patients with Kawasaki disease. J Cardiovasc Magn Reson 2006; 8: 493–498.

28. Selamet Tierney ES, Newburger JW, Graham D, Baker A, Fulton DR, Colan SD. Diastolic function in children with Kawasaki disease. Int J Cardiol 2011; 148: 309–312.

29. Bratis K, Hachmann P, Child N, et al. Cardiac magnetic resonance feature tracking in Kawasaki disease convalescence. Annals of Pediatric Cardiology 2017; 10: 18–25.

30. Iemura M, Ishii M, Sugimura T, Akagi T, Kato H. Long term consequences of regressed coronary aneurysms after Kawasaki disease: vascular wall morphology and function. Heart 2000; 83: 307–311.

31. Gordon JB, Daniels LB, Kahn AM, et al. The spectrum of cardiovascular lesions requiring intervention in adults after Kawasaki disease. JACC 2016; 9: 687–696.

32. Tsuda E, Abe T, Tamaki W. Acute coronary syndrome in adult patients with coronary artery lesions caused by Kawasaki disease: review of case reports. Cardiol Young 2011; 21: 74–82.

33. Kahn AM, Budoff MJ, Daniels LB, et al. Calcium scoring in patients with a history of Kawasaki disease. JACC Cardiovasc Imaging 2012; 5: 264–272.

34. Kahn AM, Budoff MJ, Daniels LB, Oyamada J, Gordon JB, Burns JC. Usefulness of calcium scoring as a screening examination in patients with a history of Kawasaki disease. Am J Cardiol 2017; 119: 967–971.