

Objectives: For this review, we aimed to compile published case reports from the past 20 years to review late-onset mania as one of the neuropsychiatric outcomes of stroke and its management.

Methods: literature search on Pubmed, PsychInfo, and Embase utilizing keywords combinations: Bipolar, Manic, Mania, Secondary, Stroke, Poststroke, Post-stroke, Elderly, Old, Late onset, Late-onset, Lateonset, Hemisphere, Brain, Vascular, Infarction.

Results: Among the 17 case reports, the age of onset of manic episode ranged from 47 to 86 with a mean of 67 years. Of the 17 cases, the right hemisphere was the most frequently affected (14/17, 82%), with cerebrovascular lesion involving the left hemisphere in 3 cases (17.6%).

Conclusions: Clinicians should consider mania secondary to an organic cause in patients presenting with focal or soft neurological signs or symptoms, manic episode with atypical symptoms such as visual or olfactory hallucinations, altered mental status, disorientation, impairment in memory or cognition, unusual age of onset for bipolar disorder, or unusual illness course such as single episode of mania or poor response to psychopharmacologic treatment. Some reviews suggest combination of mood stabilizers and second-generation antipsychotics. Benzodiazepines recommended as an adjunctive drug for acute management such as agitation, aggressive behavior or disinhibition.

Disclosure: No significant relationships.

Keywords: mania; late onset; post-stroke; Elderly

EPP0509

Pseudobulbar affect as an early manifestation of HIV-related toxoplasmosis

N. Arbelo^{1*}, L. Ilzarbe¹, M. Gascón González², C. Llach¹ and L. Pintor¹

¹Hospital Clínic Barcelona, Psychiatry, Barcelona, Spain and ²Hospital Clínic de Santiago, Servicio De Psiquiatría, Santiago de Compostela, Spain

*Corresponding author.

doi: 10.1192/j.eurpsy.2022.743

Introduction: Pseudobulbar affect (PBA) is an emotional disorder characterized by uncontrollable outbursts of laughing and/or crying. It is caused by lesions that damage pathways in the frontal lobe and descending to the brain stem, basis pontis and cerebellum. The main causes are neurodegenerative diseases.

Objectives: To present a case of PBA secondary to cerebral toxoplasmosis.

Methods: The present study is a case report of a patient admitted for HIV-related toxoplasmosis to our hospital. We also researched previous case reports of PBA secondary to CNS infection using a pubmed query.

Results: Mr. JA is a 38-year-old male, with no prior psychiatric or medical history. He reported having had same-sex sexual encounters previously. He was admitted for ataxia and dysarthria in a medical unit, and diagnosed of HIV infection, with a CD4 count of 19 cells/ μ L. The MRI showed a lesion of 22x19x18mm with ring enhancement predominantly in basis pontis, compatible with toxoplasmosis (Image1). Treatment with sulfadiazine, pyrimethamine and dexamethasone was initiated. After five days of hospitalization he was referred to Consultation-Liaison Psychiatry for involuntary and uncontrollable outbursts of laughing and crying,

insomnia, but no other psychopathological symptoms. Therefore, citalopram 20mg per day was started, with reduction on the frequency of outbursts.



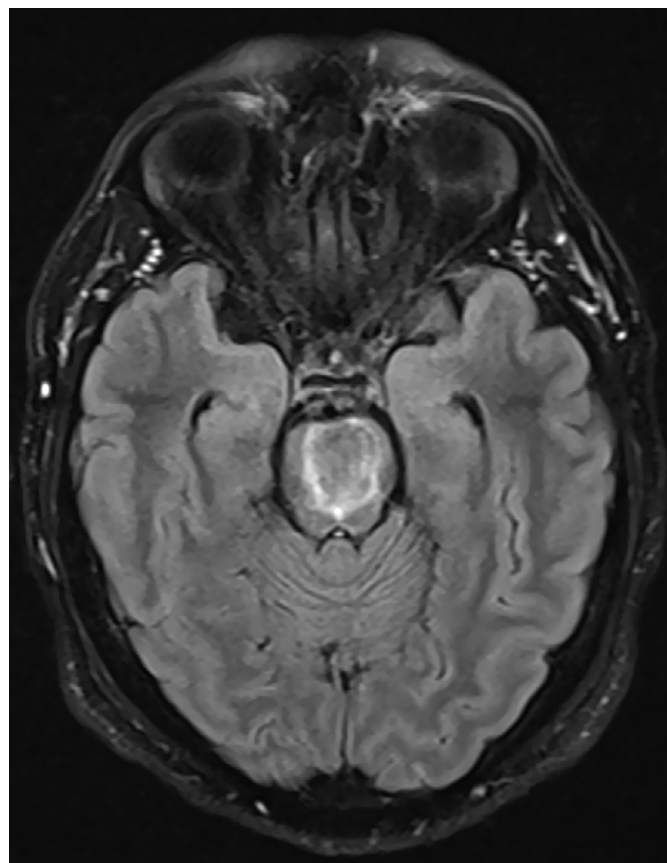

Conclusions: The clinical presentation suggested the diagnosis of PBA due to cerebral toxoplasmosis. Although we found no previous reports of PBA related to HIV infection or toxoplasmosis, the location of the toxoplasmosis lesion is congruent with the typical damaged pathways in PBA. To our knowledge, this is the first report about PBA secondary to HIV-related toxoplasmosis.

Disclosure: No significant relationships.

Keywords: HIV; toxoplasmosis; Consultation-Liaison psychiatry; pseudobulbar affect

EPP0511

Psychopathological characteristics of patients eligible for a diacetylmorphine prescription program: an ecological pilot study

I. Gothuey^{1,2}, M. Jeannin^{1*}, R. Bouzegaou³, A. Kuntz² and V. Salamin²

¹Fribourg University, Science And Medecine Faculty, Fribourg, Switzerland; ²Freiburg Mental Health Network, Adult Psychiatric Department, Marsens, Switzerland and ³Freiburg Mental Health Network, Adult Psychiatric Department, Fribourg, Switzerland

*Corresponding author.

doi: 10.1192/j.eurpsy.2022.744