Laryngology & Otology

cambridge.org/jlo

Review Article

Kin Lun Lau takes responsibility for the integrity of the content of the paper Presented at the North of England Otolaryngology Scientific Meeting 2023, 9th May 2023, Sheffield, UK

Cite this article: Lau KL, Ferozepurwalla Z. Spontaneous regression of head and neck squamous cell carcinoma: a systematic review and meta-analysis of case reports. *J Laryngol Otol* 2024;**138**:1054–1060. https://doi.org/ 10.1017/S0022215124001336

Received: 23 October 2023 Revised: 24 May 2024 Accepted: 29 May 2024 First published online: 25 November 2024

Keywords:

head and neck neoplasms; squamous cell carcinoma of head and neck; immune system

Corresponding author: Kin Lun Lau; Email: kennylau@doctors.org.uk

Spontaneous regression of head and neck squamous cell carcinoma: a systematic review and meta-analysis of case reports

Kin Lun Lau 💿 and Zarius Ferozepurwalla

Department of Cellular Pathology, Royal Victoria Infirmary, Newcastle upon Tyne, UK

Abstract

Objective. A systematic review of case reports in spontaneous regression of head and neck squamous cell carcinoma (SCC) was carried out to investigate the pattern and characteristics of this phenomenon.

Methods. A systematic search of case studies of spontaneously regressed head and neck SCC was carried out in Ovid Embase, Ovid Medline and Pubmed. Methodological quality was assessed by ascertainment of diagnosis and overall details of reports. Outcomes included patient demographics, head and neck SCC characteristics and clinical course of disease.

Results. A total of 8 cases were included and 50 per cent (n = 4) of the reported cases were SCC of the vocal folds. All cases received a surgical biopsy and three cases had possible febrile episodes preceding regression. The mean length of time to regression was 4.3 months.

Discussion. Spontaneous regression in head and neck SCC is likely to be under-reported. A better understanding of how the host immune system can instigate an antitumour response will shed light on the development of novel treatments.

Introduction

Spontaneous regression of cancer is a rare but well-documented phenomenon that occurs in various types of malignancies. It is estimated to have an incidence of up to 1 in 100 000 cases of cancer.¹ In the head and neck region, spontaneous regression has been observed in Merkel cell carcinoma, melanoma and lymphoma.²⁻⁴

Squamous cell carcinoma (SCC), which constitutes more than 90 per cent of all head and neck cancers, has also been observed to regress spontaneously.⁵ Head and neck SCC commonly arises from the epithelium of the larynx, pharynx, oral cavity, nasal cavity and paranasal sinuses. In the UK, the incidence of head and neck SCC is on the rise, but the survival rates have not been improving.⁶ Understanding the potential mechanisms of spontaneous regression could guide the development of future treatments. In this study, we performed a systematic review of case reports in spontaneous regression of head and neck SCC to investigate the pattern and characteristics of this phenomenon.

Methods

Study protocol

The review was reported in accordance with the Preferred Reporting Items for Systematic Reviews and Meta-analyses (PRISMA) guidelines.⁷

Search strategies and information sources

A systematic search using search strategies comprising keywords and Medical Subject Headings was carried out in Ovid Embase, Ovid Medline and Pubmed from inception through to February 2023. Reference lists of relevant articles were also searched.

Eligibility criteria

Published case reports, case series, letters to the editor and correspondence that met the following criteria were included: (1) patients with a documented histological or radio-logical diagnosis of head and neck SCC; (2) the primary head and neck SCC was partially or completely regressed in the absence of any substantial treatment; (3) regression were microscopically or radiologically proven; and (4) English language articles with human subjects. We excluded any conference abstracts, review articles and case series in which the analysis was pooled without description of individual primary patient data. Reports that described spontaneous regression of cutaneous SCC of the head and neck region or where spontaneous regression only occurred in a metastatic lymph node, but not the primary cancer, were also excluded.

© The Author(s), 2024. Published by Cambridge University Press on behalf of J.L.O. (1984) LIMITED

Study selection

Using the Rayyan systematic review program,⁸ search strategies were implemented with results imported onto the online platform. After removal of duplicates, two authors (KLL and ZF) independently screened titles and abstracts. Articles that did not meet the inclusion criteria were removed. Full texts of the remaining articles were retrieved and again independently reviewed by two authors (KLL and ZF). Articles that met the inclusion criteria were included and any disagreements over study inclusion were resolved by consensus.

Data collection and analysis

Two authors (KLL and ZF) independently extracted data from included studies using a standardised template. Discrepancies were resolved by consensus. Data included country and year of publication, patient demographics, underlying co-morbidities, primary site of head and neck SCC, time to proven regression and follow-up duration. Potential events that could have contributed to spontaneous regression were noted, such as any documented febrile illness, recent vaccinations or any significant events of interest. Descriptive statistics were used to report patient demographics and clinical characteristics. Frequency and percentages were used to describe dichotomous variables.

Methodologic quality

To assess the quality of the included studies, two authors (KLL and ZF) independently appraised the study quality with a published standardised evaluation protocol and adapted it for this study.⁹ Elements assessed included ascertainment of diagnosis and regression, consideration of misdiagnosis, follow-up period and overall details of reporting.

Results

Study characteristics

A total of 505 references were identified, of which 162 references were duplicates and removed. The remaining 343 references were screened on title and abstract, of which 318 were irrelevant and removed. The remaining 25 references were reviewed in full and 17 were excluded, with reasons illustrated on the PRISMA flow diagram (Figure 1). A total of eight articles met the inclusion criteria and were included in the final study. These reports described eight individual patients from seven countries (Table 1). All reports had been published since 2004. Two cases were from the USA (2020, 2022), with one case each from Japan (2004), India (2018), Brazil (2014), New Zealand (2015), Lithuania (2017) and the UK (2022).

Case characteristics of included studies

The median age of patients was 66 years (range, 10-77 years). Six patients were male and two were female. Hoarseness was the most common presenting symptom (n = 3) in the included reports. Other cases presented with stridor (n = 1), floor of mouth swelling (n = 1), oral cavity ulceration (n = 1) and dysphagia (n = 2). Five cases were fit and well with no significant past medical history. The primary sites of the SCC were recorded as vocal fold (n = 4), floor of mouth (n = 2), tongue (n = 1) and tonsil (n = 1).

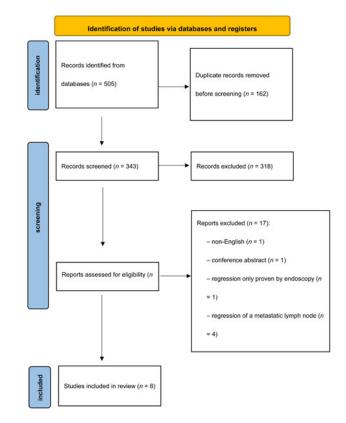

Figure 1. PRISMA flow diagram. SCC = squamous cell carcinoma

Case 1 was a recurrent disease and the others were all first presentations of new malignancies. Two of the reports did not specify the clinical stage of disease at diagnosis and the other 6 cases were staged as T1N0M0 (n = 2), T3N0M0 (n = 2), T3N1M0 (n = 1) and T4aN0M0 (n = 1). Only one of the eight cases was p16 human papillomavirus (HPV)-positive while three cases were negative for p16 immunochemistry testing. The remainder four cases did not have a documented p16 HPV status.

Clinical course characteristics of included studies

Case 3 had a documented febrile illness prior to spontaneous regression of disease. This patient was admitted to hospital for prolonged septicaemia secondary to peritonitis after his percutaneous endoscopic gastrostomy insertion. He was noted to have a swinging fever for 14 days. Cases 6 and 8 had a possible febrile illness. Case 6 was diagnosed with influenza shortly after biopsy and treated with a course of oseltamivir. Case 8 received two coronavirus disease 2019 (Covid-19) AstraZeneca vaccinations at two and five months after diagnosis, with possible vaccination-related fever. Case 5 received surgical tracheostomy.

All cases received a surgical biopsy at presentation to obtain the initial diagnosis. No adjuvant chemotherapy or radiotherapy was administered in any included cases. Three cases received surgical resections where on subsequent histological examination the primary tumour was observed to have regressed. The mean length of time from diagnosis to proven regression was 4.3 months (range, 1–10 months).

Methodological quality

The diagnosis of head and neck SCC in all eight included reports was ascertained by histological examination

Table 1. Details of head and neck squamous cell carcinoma spontaneous regression case reports

Study	Country, age, gender, co-morbidities	Presentation	Diagnosis	Follow up (months)	Time from confirmed diagnosis to clinical regression of tumour (months)	Documented events preceding spontaneous regression	
Oya (2004) ¹⁰	Japan, 73M, advanced dementia	Floor of mouth swelling	SCC of oral tongue, stage unknown (recurrent disease), p16 status unknown	43	4	None of note	
De Andrade Sousa (2014) ¹¹	Brazil, 62M, no co-morbidities	Oral cavity ulceration 7 months	SCC of oral cavity, stage unknown, p16 status negative	70	3	None of note	
Sipaul (2015) ¹²	New Zealand, 66M, no co-morbidities	Hoarseness 2 months	SCC of left glottis, T3N0M0, p16 status unknown	72	10	Peritonitis after percutaneous endoscopic gastrostomy, hospitalised with swinging pyrexia for 14 days	
Uloza (2017) ¹³	Lithuania, 10M, no co-morbidities	Hoarseness 2 years	SCC of left glottis, T1aN0M0, p16 positive	12	1	None of note	
Bhardwaj (2018) ¹⁴	India, 66M, no co-morbidities	Stridor	SCC of left vocal fold, T3N1M0, p16 status unknown	29	Unknown	Received surgical tracheostomy for stridor	
Watkins (2020) ¹⁵	USA, 62M, no co-morbidities	Hoarseness 6 months	SCC of left vocal fold, T1aN0M0, p16 negative	96	1	Episode of influenza illness	
Kumaresan (2022) ¹⁶	USA, 77F, Ménière's disease and trigeminal neuralgia	Dysphagia 2 weeks	SCC of oral tongue, T3N0M0 (at initial diagnosis), p16 status unknown	14	Unknown	None of note	
Lau (2022) ¹⁷	UK, 66F, type 2 diabetes, spinal stenosis, liver cirrhosis, arthritis	Dysphagia 4 months	SCC of tonsil, T4aN0Mx, p16 negative	12	7	Received two doses of AstraZeneca vaccine	

SCC = squamous cell carcinoma

(Table 2). Regression of tumour was proven by histological examination in five of eight cases, with three cases proven by radiological imaging. The possibility of misdiagnosis was considered in five of eight cases. The minimal follow-up time of the reports was 12 months (maximum, 96 months; mean, 43.5 months). All included studies reported no reoccurrence of disease at the time of publication. Cases 5 and 7 did not provide a reliable length of time between diagnoses to regression. In conclusion, seven of the eight studies were determined to have a low risk of bias and one was determined to have a moderate risk of bias.

Discussion

The case report is often criticised for its heterogeneity, uncontrolled design and risk of bias. However, in rare cases where no higher-level evidence is available, case reports have proven to be a great resource for clinicians. Systematic review and meta-analysis of case reports has been performed in the literature to study uncontrolled and rare events such as emergency treatment for aortic dissection¹⁸ and, more recently, cardiac events after Covid-19 vaccines.¹⁹ The evidence inferred from these studies has proven useful in clinical decision making. In

follow-up Incidences of head and neck squamous cell carcinoma spontaneous regression

Historic reviews have put the rate of spontaneous regression at between 1 in 80 000 and 1 in 100 000.¹ Reports of certain types of malignancies regressing are more common than for others, with 1 in 400³ in metastatic melanoma and up to 1 in 100 in metastatic clear cell renal carcinoma.²⁰ Other common forms of malignancies that have a higher spontaneous regression rate include leukaemia and lung cancer.²¹ In contrast, only eight cases of head and neck SCC spontaneous regression were identified in this study. A possible explanation is that head and neck cancers have a lower incidence than the above cancers worldwide.²²

this study, we employed the same design to investigate the char-

acteristics of head and neck SCC spontaneous regressions.

Reports of spontaneous regressions of all malignancies have surged in recent years. A review performed in 2005 estimated 10 reports per year from 1987 to 2003, while a recent study revealed 89 cases were published in 2021 alone.^{23,24} This can be explained by the shift towards evidence-based research in modern medicine, which has made clinicians aware of the importance of biomedical research and encouraged more peerreviewed publications. Accordingly, a 9 per cent yearly increase

Table 2. Methodological quality of included case reports

	Ascertainment		Causality		Reporting				
Study	Diagnosis confirmed by (score)	Regression proven by (score)	Confirmation of Squamous cell carcinoma diagnosis or considered misdiagnosis (score)	Follow up of minimum of one year? (score)	Does the report provide sufficient details to allow analysis? (score)	Staging of disease (score)	p16 status (score)	Clear timeframe from diagnosis to regression (score)	Risk of bias
Oya (2004) ¹⁰	Biopsy and histology (1)	Radiology (0)	Not discussed (0)	Yes (1)	Yes (1)	No (0)	No (0)	Yes (0.5)	Moderate (3.5)
De Andrade Sousa (2014) ¹¹	Biopsy and histology (1)	Biopsy and histology (1)	Discussed (1)	Yes (1)	Yes (1)	No (0)	Yes (0.25)	Yes (0.5)	Low (5.75)
Sipaul (2015) ¹²	Biopsy and histology (1)	Resection and histology (1)	Discussed (1)	Yes (1)	Yes (1)	Yes (0.25)	No (0)	Yes (0.5)	Low (6.75)
Uloza (2017) ¹³	Biopsy and histology (1)	Resection and histology (1)	Discussed (1)	Yes (1)	Yes (1)	Yes (0.25)	Yes (0.25)	Yes (0.5)	Low (6)
Bhardwaj (2018) ¹⁴	Biopsy and histology (1)	Radiology (0)	Discussed (1)	Yes (1)	Yes (1)	Yes (0.25)	No (0)	No (0)	Low (4.25)
Watkins (2020) ¹⁵	Biopsy and histology (1)	Biopsy and histology (1)	Not discussed (0)	Yes (1)	Yes (1)	Yes (0.25)	Yes (0.25)	Yes (0.5)	Low (5)
Kumaresan (2022) ¹⁶	Biopsy and histology (1)	Biopsy and histology (1)	Not discussed (0)	Yes (1)	Yes (1)	Yes (0.25)	No (0)	No (0)	Low (4.25)
Lau (2022) ¹⁷	Biopsy and histology (1)	Radiology (0)	Discussed (1)	Yes (1)	Yes (1)	Yes (0.25)	Yes (0.25)	Yes (0.5)	Low (5)

A total score out of 6 is given to each report: a score of 0 to 2 is regarded as high risk of bias, a score of 2.1 to 4 is regarded as moderate risk of bias and a score of 4.1 to 6 is regarded as low risk of bias

in published scientific papers was observed over the past decade.²⁵ This is consistent with our findings, where 7 out of 8 of the case reports of head and neck SCC spontaneous regression were published within the past 10 years.

Case characteristics: are subsets of head and neck squamous cell carcinoma more likely to regress than other subsets?

Epidemiological studies showed males are more likely to develop head and neck SCC in a ratio of 2:1 to 15:1, depending on the site of disease.²⁶ The majority of the patients are also over 50 years old.²⁷ This is in keeping with our findings, where patients had a median age of 66 years and 6 out of 8 cases were males, reflecting that demographics are unlikely to be a factor in head and neck SCC spontaneous regression.

Head and neck SCC can present with a wide range of symptoms depending on the site of primary disease. Cancers arising from the larynx will usually present with hoarseness or stridor acutely, whereas cancers of the pharynx and oral cavity can present with dysphagia and/or oral ulcerations. Among the cases in this study, patients all presented with expected symptoms with respect to the function of the primary site of tumour. This shows that head and neck SCC which go on to regress spontaneously can often have a typical presentation.

Spontaneous regression has been documented to occur in both early and late stages of malignancies.²⁸ Logically, an early-stage tumour should be more likely to regress. However, in some tumours, such as neuroblastoma, advanced stages of disease are known for their tendency to undergo spontaneous regression.²⁹ A subset of late-stage neuroblastoma (stage 4S) has a low telomerase activity, and telomere shortening has been suggested to be an explanation for spontaneous regression in this subset of patients.³⁰ This trend was not observed in any current studies in head and neck cancers. Amongst the head and neck SCCs that had been formally staged in this study, two were T1, three were T3 and one was T4, therefore our findings did not confirm that stage of head and neck SCC at diagnosis was associated with spontaneous regression.

Currently, HPV testing is performed for all new oropharyngeal cancers in the UK and USA as per the relevant guidelines.^{31,32} Routine testing for other head and neck cancer sites is not recommended. In our study, p16 immunohistochemistry was performed in two of four oropharyngeal SCCs and in two of four laryngeal SCCs. Only one spontaneously regressed laryngeal cancer was found to be HPV p16-positive. In cervical intraepithelial neoplasia, where HPV is known to be a risk factor, lesions associated with HPV16 are less likely to resolve spontaneously.³³ Whether the same is true in the head and neck requires larger-scale studies, and perhaps premalignant dysplastic lesions could be investigated as they have a spontaneous regression rate as high as 20 per cent.³⁴

The latest American Joint Committee on Cancer (eighth edition) guideline recommends that for metastatic p16-positive SCC in the upper jugular lymph nodes with unknown primary, staging of the disease should be on the assumption that the primary is in the oropharynx.³⁵ While this represents a population of microscopic tumours not detectable by direct endoscopic visualisation or radiological imaging, some of these primary cancers could have spontaneously regressed after nodal spread. This sequence of events was observed in case 7, where the primary oral cavity SCC had spontaneously regressed but a level II node was revealed

to be positive for SCC on neck dissection. The incidence of spontaneous regression is likely to be higher if a proportion of unknown primary cases was in fact spontaneously regressed head and neck SCC.

On the other hand, there are reports of head and neck SCC where only the nodal disease had spontaneously regressed.^{36,37} In these cases, the primary tumour was still present when the cervical node metastasis had disappeared without substantial treatment. Interestingly, only the regressed lymph node had been biopsied prior to surgical resection; the primary tumours at the roof of the tongue and the inferior pole of the left tonsil in the two cases were diagnosed radiologically. This is in concordance with the current thinking that biopsy-related micro-trauma to the tumour could incite an immune-modulated response.

Mechanism of spontaneous regression

Numerous mechanisms of spontaneous regression, such as epigenetics, hormonal changes and loss of telomerase activity, have been studied.³⁸ In the current literature, however, the prevailing view is that regression is modulated by a host immune response against the tumour.²⁸ How this immune response is triggered remains a research area of great interest and some proposed mechanisms were demonstrated in our review.

- Eight individual patients from seven countries were reported to have a spontaneously regressed head and neck squamous cell carcinoma
- The sites of the primary were at the larynx and oral cavity, in various stages from T1 to T4, and only one case was p16 HPV positive
- Biopsy-related trauma and micro-disruption of tumour could induce an antitumour immune response, leading to spontaneous regression, and one case had a documented prolonged febrile illness as a precursor event
- Regional induced hyperthermia therapy could have a role in the treatment of head and neck cancers
- Spontaneous regression in head and neck SCC is rare but likely to be under-reported
- A better understanding of how the host immune system can instigate an antitumour response will shed light on developments of novel treatment modalities

Biopsy micro-trauma

Ablation of the primary tumour can induce regression in a distant tumour, which is termed an abscopal effect. The antitumour immune response in these cases is mediated by the upregulation of heat-shock proteins, neoantigens and cytotoxic T cells.³⁹ This mechanism is thought to be shared by micro-disruption of a tumour in biopsies as well.⁴⁰ Operative trauma has been shown to be associated with subsequent regression of the tumour in large case series.^{41,42} However, these reviews were published in the last century and are largely outdated. It is difficult to determine if there is an association between spontaneous regressions and biopsy-related trauma. This is because in modern practice, suspicious lesions would almost always be biopsied in the first instance as part of the diagnostic work up. Similarly, in our review, all cases of head and neck SCC spontaneous regressions were preceded by biopsies and, in one case, partial resection of the tumour.

We should expect a much higher incidence of spontaneous regression if biopsy trauma could indeed trigger an antitumour immune response. Nowadays, treatments are always commenced expeditiously on a positive cancer diagnosis. Tumours which otherwise could have spontaneously regressed are promptly treated and the subsequent regression of disease will be attributed to the oncological treatments. In fact, six of eight cases in our review had either refused, delayed or been deemed unfit for treatment, thus allowing interval time for spontaneous regression to take place.

Febrile illness and hyperthermia

Cases of spontaneous regression are often preceded by a febrile illness.43 Sustained hyperthermia has been shown to inhibit tumour cell proliferation in in vitro studies.44 Cytotoxicity modulated by various compartments of the immune system such as CD8+ T cells, natural killer cells and MHC class ligands are all enhanced when heated at 39.5 to 45°C.45 In fact, induced hyperthermia has been used as an adjunct therapy in a wide range of cancers.⁴⁶ In our review, only case 3 had a documented prolonged febrile illness as a precursor event. Case 6 reported an episode of influenza but there was no mentioning of fever. Case 8 received two doses of AstraZeneca Covid-19 vaccinations, of which fever is a common side effect. Retrospectively, it is difficult to determine if these patients had any true febrile illnesses prior to tumour regression. Nonetheless, hyperthermia therapy has been adopted as standard treatment protocol in a number of centres internationally.⁴⁷ Randomised controlled trials have demonstrated that regional therapeutic hyperthermia, as an adjunct to chemoradiotherapy in the treatment of head and neck cancers, is associated with a higher complete response rate and longer disease-free survival.48,49

Micro-organism and oral cavity microbiome

The role of micro-organisms in cancer therapy was first explored with Coley's toxin, where injection of heat-killed micro-organisms was used for the treatment of sarcomas. Modern treatment of urinary bladder cancer involves injection of *Mycobacterium bovis* directly into the bladder. The reason for the therapeutic effect is thought to be an increased expression of interleukins, interferons and tumour necrosis factors.⁵⁰ In our review, only one patient hospitalised with peritonitis had a definitive bacterial infection preceding regression of tumour. He also had a prolonged swinging fever, which in itself could have triggered an antitumour response, as discussed. How the microbiome exerts its effect on the head and neck tumour microenvironment is unclear, but it has emerged as an active research area in recent studies.⁵¹

Methodological quality

Case reports have variable levels of inferences and bias. It is imperative that the individual reports are appraised when conducting a systematic review. A major uncertainty concerning spontaneous regression of tumours is whether the lesion was malignant to begin with. In our review, all eight head and neck SCCs were confirmed by a histological diagnosis. A majority of these diagnoses were reviewed to confirm the initial diagnosis or considered for a possibility of misdiagnosis after spontaneous regression was observed. The quality appraising framework used in this study was adopted from a widely implemented instrument that considers four domains of a case report: selection, ascertainment, causality and reporting.⁹ The selection domain was excluded from our quality appraisal because the reporting of these cases will inherently not be representative of the whole experience of the centre. Cases of spontaneous regression are rare and could often be under-reported for reasons such as patients lost to follow up or uncertainties around this phenomenon.

Limitations

The quality of systematic review is contingent on the quality of evidence from the individual included studies. Case reports being retrospective in nature would mean some aspects of interest, such as the presence of febrile illness, were missing and susceptible to recall bias. The small case numbers also made data generalisation unreliable, but this is limited by the rarity of head and neck SCC spontaneous regression cases.

Conclusion

Management of head and neck cancer has drastically changed over the years, with the increased awareness of HPV-related head and neck SCC and the concurrent decreased incidence of tobacco-related cases. Spontaneous regression in head and neck SCC is rare but, as discussed, likely to be under-reported. We hope our review can facilitate the detection of similar cases. A better understanding of how the host immune system can instigate an antitumour response will shed light on developments of novel treatment modalities.

Acknowledgements. We would like to thank Mr Liam Flood for the invitation for a review article on such a fascinating topic and his contribution to our final manuscript.

Data availability statement. The data that support the findings of this study are available from the author KLL on reasonable request.

Competing interests. None declared

References

- 1 Jessy T. Immunity over inability: the spontaneous regression of cancer. J Nat Sci Biol Med 2011;2:43
- 2 Connelly TJ, Cribier B, Brown TJ, Yanguas I. Complete spontaneous regression of Merkel cell carcinoma: a review of the 10 reported cases. *Dermatol Surg* 2000;26:853–6
- 3 Dunn GP, Lewis Jr JS, Sunwoo JB, Uppaluri R. Spontaneous regression of cutaneous head and neck melanoma: implications for the immunologic control of neoplasia. *Head Neck* 2008;**30**:267–72
- 4 Buckner TW, Dunphy C, Fedoriw YD, van Deventer HW, Foster MC, Richards KL *et al.* Complete spontaneous remission of diffuse large B-cell lymphoma of the maxillary sinus after concurrent infections. *Clin Lymphoma Myeloma Leuk* 2012;**12**:455–8
- 5 Marur S, D'Souza G, Westra WH, Forastiere AA. HPV-associated head and neck cancer: a virus-related cancer epidemic. *Lancet Oncol* 2010;11:781–9
- 6 Hunter KD, Parkinson EK, Harrison PR. Profiling early head and neck cancer. *Nat Rev Cancer* 2005;5:127–35
- 7 Moher D, Liberati A, Tetzlaff J, Altman DG for the PRISMA Group. Preferred reporting items for systematic reviews and meta-analyses: the PRISMA statement. *Ann Intern Med* 2009;**151**:264–9
- 8 Ouzzani M, Hammady H, Fedorowicz Z, Elmagarmid A. Rayyan—a web and mobile app for systematic reviews. *Syst Rev* 2016;5:1-10
- 9 Murad MH, Sultan S, Haffar S, Bazerbachi F. Methodological quality and synthesis of case series and case reports. *BMJ Evid Based Med* 2018;23:60-3
- 10 Oya R and Ikemura K. Spontaneous regression of recurrent squamous cell carcinoma of the tongue. *Int J Clin Oncol* 2004;**9**:339–42.
- 11 de Andrade Sousa A, Rena RL, Silva GS, Soares JMA, Porcaro-Salles JM, Nunes L, et al. Spontaneous remission of a squamous cell carcinoma of the floor of the mouth. J Cranio-Maxillofac Surg 2014;42:1536–9.
- 12 Sipaul F, Ling B, Mason C and Keast A. Spontaneous regression of laryngeal squamous cell carcinoma. J Laryngol Otol. 2015;129:1248–50.
- 13 Uloza V, Ulozaite N, Vaitkus S and Sarauskas V. Spontaneous regression of laryngeal carcinoma in 10 year old boy: a case report and review of literature. *Int J Pediatr Otorhinolaryngol.* 2017;103:10–3.
- 14 Bhardwaj VM and Jain PK. Spontaneous regression of supraglottic squamous cell carcinoma: A clinical case report. J Head Neck Physicians Surg 2018;6:93.

- 15 Watkins MO, Tate AD, Lewis JS Lewis, Garrett JS. Spontaneous regression of laryngeal squamous cell carcinoma after biopsy. *Ear Nose Throat J* 2022;101:59–61.
- 16 Kumaresan T, Rodriguez D, Preece J, Kmeid M, Foulke L and Gildener-Leapman N. Oral tongue spontaneous tumor regression after biopsy: a case report and genomic profile. *Ear Nose Throat J* 2022:01455613221100034.
- 17 Lau KL, Lee CW, Tustin H and Stafford F. Spontaneous regression of advanced-stage oropharyngeal squamous cell carcinoma. J Laryngol Otol 2022;136:882–4.
- 18 Murad MH, Rizvi AZ, Malgor R, Carey J, Alkatib AA, Erwin PJ et al. Comparative effectiveness of the treatments for thoracic aortic transaction. J Vasc Surg 2011;53:193–9.e1–21
- 19 Fazlollahi A, Zahmatyar M, Noori M, Nejadghaderi SA, Sullman MJ, Shekarriz-Foumani R *et al.* Cardiac complications following mRNA COVID-19 vaccines: a systematic review of case reports and case series. *Rev Med Virol* 2022;**32**:e2318
- 20 Buchler T, Fiser L, Benesova J, Jirickova H, Votrubova J. Spontaneous regression of metastatic renal cell carcinoma after SARS-CoV-2 infection: a report of two cases. *Curr Oncol* 2021;28:3403–7
- 21 Radha G, Lopus M. The spontaneous remission of cancer: current insights and therapeutic significance. *Transl Oncol* 2021;14:101166
- 22 Sung H, Ferlay J, Siegel RL, Laversanne M, Soerjomataram I, Jemal A et al. Global cancer statistics 2020: GLOBOCAN estimates of incidence and mortality worldwide for 36 cancers in 185 countries. CA Cancer J Clin 2021;71:209–49
- 23 Hobohm U. Fever and cancer in perspective. Cancer Immunol Immunother 2001;50:391-6
- 24 Žarković N, Jaganjac M, Žarković K, Gęgotek A, Skrzydlewska E. Spontaneous regression of cancer: revealing granulocytes and oxidative stress as the crucial double-edge sword. Front Biosci (Landmark Ed) 2022;27:119
- 25 Landhuis E. Scientific literature: information overload. *Nature* 2016;**535**:457–8
- 26 Mehanna H, Paleri V, West CML, Nutting C. Head and neck cancer—part 1: epidemiology, presentation, and prevention. *BMJ* 2010;**341**;c4684
- 27 Gormley M, Creaney G, Schache A, Ingarfield K, Conway DI. Reviewing the epidemiology of head and neck cancer: definitions, trends and risk factors. Br Dent J 2022;233:780–6
- 28 Papac RJ. Spontaneous regression of cancer. Cancer Treat Rev 1996;22:395-423
- 29 Brodeur GM. Spontaneous regression of neuroblastoma. *Cell Tissue Res* 2018;**372**:277-86
- 30 Hiyama E, Hiyama K, Yokoyama T, Matsuura Y, Piatyszek MA, Shay JW. Correlating telomerase activity levels with human neuroblastoma outcomes. *Nat Med* 1995;1:249–55
- 31 Craig SG, Anderson LA, Schache AG, Moran M, Graham L, Currie K et al. Recommendations for determining HPV status in patients with oropharyngeal cancers under TNM8 guidelines: a two-tier approach. Br J Cancer 2019;120:827–33
- 32 Lewis Jr JS, Beadle B, Bishop JA, Chernock RD, Colasacco C, Lacchetti C et al. Human papillomavirus testing in head and neck carcinomas: guideline from the College of American Pathologists. Arch Pathol Lab Med 2018;142:559–97
- 33 Trimble CL, Piantadosi S, Gravitt P, Ronnett B, Pizer E, Elko A et al. Spontaneous regression of high-grade cervical dysplasia: effects of human papillomavirus type and HLA phenotype. Clin Cancer Res 2005;11:4717–23
- 34 Rastogi V, Puri N, Mishra S, Arora S, Kaur G, Yadav L. An insight to oral epithelial dysplasia. *Int J Head Neck Surg* 2013;**4**:74–82

- 35 Lydiatt WM, Patel SG, O'Sullivan B, Brandwein MS, Ridge JA, Migliacci JC et al. Head and neck cancers—major changes in the American Joint Committee on Cancer eighth edition cancer staging manual. CA Cancer J Clin 2017;67:122–37
- 36 Kurita M, Hirano K, Ebihara S, Takushima A, Harii K, Fujino T *et al.* Spontaneous regression of cervical lymph node metastasis in a patient with mesopharyngeal squamous cell carcinoma of the tongue: possible association between apoptosis and tumor regression. *Int J Clin Oncol* 2007;**12**:448–54
- 37 Seo S, Rooper L, Seiwert TY, Fakhry C. Spontaneous regression of an human papillomavirus-positive oropharyngeal squamous cell carcinoma. *Head Neck* 2023;45(1):E1-4
- 38 Bodey B. Spontaneous regression of neoplasms: new possibilities for immunotherapy. Expert Opin Biol Ther 2002;2:459–76
- 39 Ngwa W, Irabor OC, Schoenfeld JD, Hesser J, Demaria S, Formenti SC. Using immunotherapy to boost the abscopal effect. *Nat Rev Cancer* 2018;18:313–22
- 40 Lopez-Pastorini A, Plönes T, Brockmann M, Ludwig C, Beckers F, Stoelben E. Spontaneous regression of non-small cell lung cancer after biopsy of a mediastinal lymph node metastasis: a case report. J Med Case Rep 2015;9:1–4
- 41 Cole WH. Efforts to explain spontaneous regression of cancer. J Surg Oncol 1981;17:201–9
- 42 Challis GB, Stam HJ. The spontaneous regression of cancer: a review of cases from 1900 to 1987. Acta Oncol 1990;29:545-50
- 43 Cann SH, Van Netten JP, Van Netten C. Dr William Coley and tumour regression: a place in history or in the future. *Postgrad Med J* 2003;**79**:672–80
- 44 Curley SA, Palalon F, Sanders KE, Koshkina NV. The effects of noninvasive radiofrequency treatment and hyperthermia on malignant and nonmalignant cells. *Int J Environ Res Public Health* 2014;**11**:9142–53
- 45 Gao S, Zheng M, Ren X, Tang Y, Liang X. Local hyperthermia in head and neck cancer: mechanism, application and advance. Oncotarget 2016;7:57367
- 46 Wust P, Hildebrandt B, Sreenivasa G, Rau B, Gellermann J, Riess H et al. Hyperthermia in combined treatment of cancer. Lancet Oncol 2002;3:487–97
- 47 Chia BSH, Ho SZ, Tan HQ, Chua MLK, Tuan JKL. A review of the current clinical evidence for loco-regional moderate hyperthermia in the adjunct management of cancers. *Cancers (Basel)* 2023;15:346
- 48 Kang M, Liu W-Q, Qin Y-T, Wei Z-X, Wang R-S. Long-term efficacy of microwave hyperthermia combined with chemoradiotherapy in treatment of nasopharyngeal carcinoma with cervical lymph node metastases. *Asian Pac J Cancer Prev* 2013;14:7395–400
- 49 Ren G, Ju H, Wu Y, Song H, Ma X, Ge M et al. A multicenter randomized phase II trial of hyperthermia combined with TPF induction chemotherapy compared with TPF induction chemotherapy in locally advanced resectable oral squamous cell carcinoma. Int J Hyperthermia 2021;38:939–47
- 50 Kucerova P, Cervinkova M. Spontaneous regression of tumour and the role of microbial infection–possibilities for cancer treatment. *Anticancer Drugs* 2016;27:269
- 51 Hayes RB, Ahn J, Fan X, Peters BA, Ma Y, Yang L et al. Association of oral microbiome with risk for incident head and neck squamous cell cancer. JAMA Oncol 2018;4:358–65